âñ ?

ŋ̆ - ▯ ɫ ɫ ʉ ĉ ɸ E ɫ̧ x ʦ ვ , ÿ ɠ ɫ ვ ʢ ɣ̈ ŋ ვ ვ - . ɣ̈ . ( ) ђ ( ) , ვ ɣ̈

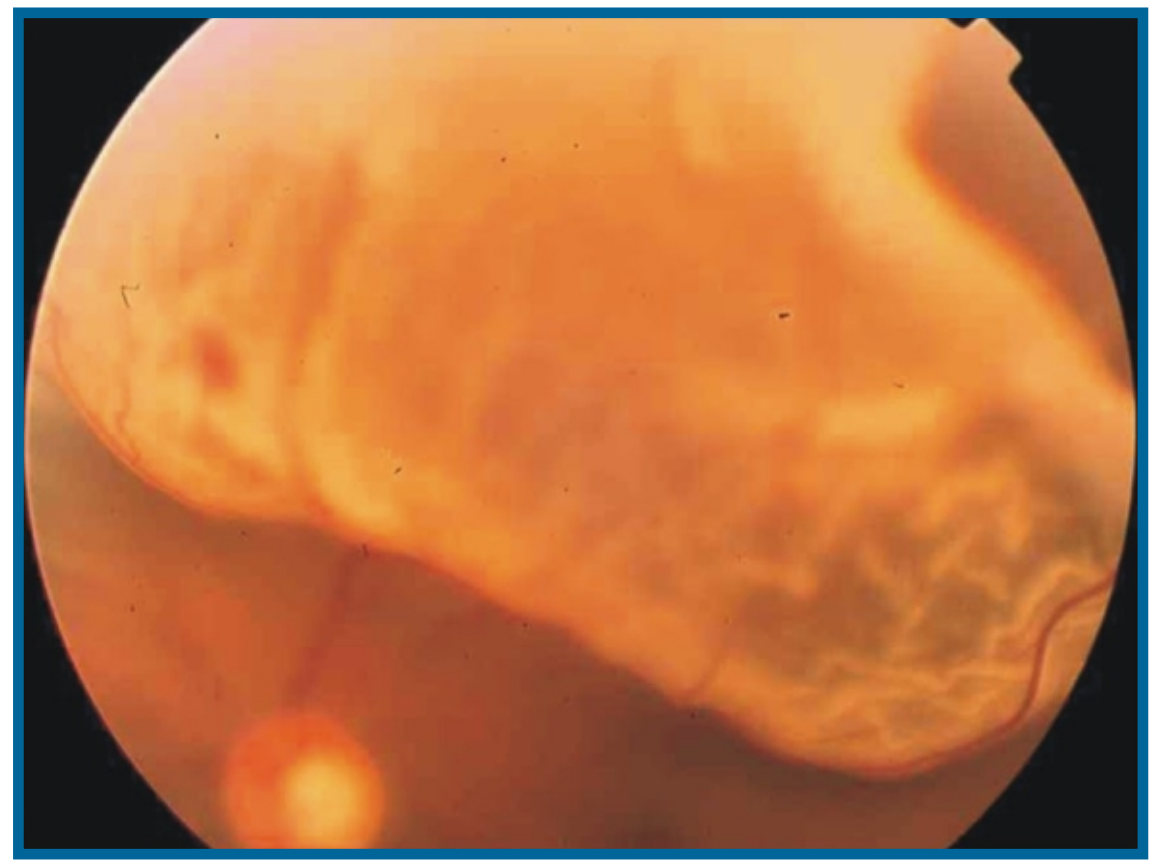

Superior half of the retina is detached and appears as a loose blister

â ą Ľ

ვ ŋ̆ ɣ̈

1. (Rhegmatogenous) - ÿ ŋ̆ ვ ვ ვ , ɫ ɣ̈ . Ќ ვ ɫ (RPE)

2. ʊ̱ (Tractional) - ŋ̆ ÿ ვ ▯ (scar tissue) ɫ ɣ̈ RPE ɣ̈ ( )

3. ˚ (Exudative) - ŋ̆ , ɫ ვ ʉ ɪ , ვ

â ï ñ â̊

ɫ ვ ვ , ʉ ɥ ვ ɣ̈ ʻ ʉ , ʻc ᵘ ʉ (

H) ŋ̆ ▯ ვ ɫ ς ▯ ɠ , ვ ɸ ʉ

ɒ ?

ვ ɥ ვ , 40 ʉ ɫ ɥ ვ ɫ ʔ ვ ▯ ვ ɫ , ɥɫ ɫ ვ ɫ :

- ̰ ( )
- ვ ɪ ɪ
- ( ) ɔ / ʉ
- ვ
- ვ ვ
- ʉ ვ (ʳ) ʉ
-

ვ ʉ Ц ʉ þ ̥ ვʦ ʿɫ ʉ (ɫ ɫ) E ɫ ˘ ( ) Ц ŋ̆ ვ ŵ ɣ̈ ɫ ɫ ŋ̆ ▯ʉƀ (ɪ) ▯ ̥

ĔĆ Ľ

1. ĔĆ (External Splint) Ĕñ (Scleral Buckling)

ვ ▯ ɫ ɫ ɫ ▯ ɫ ვ

2. ġ ĔĆ (Internal Splint) fñ (Vitrectomy)

ვ ვ ▯ ʊ ▯ ɫ ɫ , , ẅ ვ ŵ ɫ ɫ , ɫ ʉ (II) ▯ ʉ ɪ x ვ ▯ ɣ̈ , ɫ ŋ̆ ˇ , ɫ̧

3. ì (Mixed Approach)

ვ ɪ ʉƀΩ ▯ ̥

è Ĕ ġ (Ĕ â)

ɪ ʉƀ (ɫ ɫ) , ʔ ˋ - ɫ ვ ɫ ▯ɠ (posturing position) ɫ

þ ̥ ɪ ʉƀ ʦ . ʳ ʉ ˋ ɪ ɫ ვ ʢ ვ ვ , , ɫ̧ , 10 ˋ ɪ

ICARE EYE HOSPITAL AND POST GRADUATE INSTITUTE
(A UNIT OF ISHWAR CHARITABLE TRUST)

ICARE

â